



## Blount Disease, Vitamin D Deficiency, and Associated Comorbidities: A Review and Meta-Analysis

Albaraa Altowigri<sup>1\*</sup>, Hyder Osman Mirghani<sup>2</sup>

<sup>1</sup>Department of Orthopedics, Faculty of Medicine, University of Tabuk, Saudi Arabia.

<sup>2</sup>Department of Internal Medicine and Endocrine, Faculty of Medicine, University of Tabuk, Saudi Arabia.

### ABSTRACT

Varus deformities of the lower limbs are common problems in both children (Blount disease), and the older age group. The classification and management is a great challenge requiring a multidisciplinary approach to prevent a recurrence. In addition, the associated morbidities need earlier detection and management. The current review highlighted the etiology, epidemiology, diagnosis, treatment, prognosis, and recurrence. Importantly, the review assessed the associated comorbidities that if not corrected might negatively affect the prognosis and endanger the patient's life. We searched the PubMed, Cochrane Library, and Google Scholar for recent trends in varus deformities; in addition, we searched the grey literature and screened the references of the included studies. The keywords "Varus deformities", "Blount disease", "rickets", "vitamin D deficiency", were used with protean "AND and OR". We identified 245 articles, of them eight full text were screened, and only three evaluated the association of Blount disease and vitamin D deficiency and were eligible for meta-analysis., other studies were included in a narrative review. The studies pooled in the meta-analysis included 1924 patients and 1661 events. No association was evident between vitamin D deficiency and BD (odds ratio, 4.13, 95% CI, 0.45-38.10, P-value, 0.21). However, the small number of the study included and considerable heterogeneity limited our results ( $I^2=93\%$ , Chi-square, 28.79, and  $df=2$ ). Further studies evaluating this important topic are recommended.

**Keywords:** Blount disease, Management, The confusing tale, Vitamin D deficiency, Rickets

**Corresponding author:** Albaraa Altowigri

**e-mail** ✉ [aaltowijri@ut.edu.sa](mailto:aaltowijri@ut.edu.sa)

**Received:** 04 November 2020

**Accepted:** 27 February 2021

### INTRODUCTION

Tibial deformities are common among children; they are either congenital or acquired. The management is faced with problems, obstacles, and complications (Tsibidakis *et al.*, 2014). Taylor Spatial Frame has shown success among children with morbid obesity with minimal complications (Li *et al.*, 2013). Fixation methods and osteotomy are effective; other surgical management includes lateral hemiepiphysyodesis and physal bar resection. However, uniform weight distribution across the knee joint is vital (Vukašinović *et al.*, 2013; Huang *et al.*, 2014). Tibia vara (Blount's disease) is the most common cause of genu varum deformity among adolescents and children worldwide, the uneven stress distribution on foot bones and changes in loading of knee menisci, tibial articular cartilage, and subchondral bone was documented (Özkan *et al.*, 2013). Obesity is a common risk factor for both tibia vara and slipped upper femoral epiphysis. Besides, the later deformities were found to co-exist (Sanghrajka *et al.*, 2012; Jamil *et al.*, 2015). Blount's disease (BD) is essentially multifactorial and the association with hypertension, vitamin D deficiency, morbid obesity, and rheumatic disorders was observed (Pereira-Santos *et al.*, 2015; Taussig *et al.*, 2016; Rasheed *et al.*,

2020). A multidisciplinary approach is needed to avoid treatment failure and recurrence. Thus, this review assessed investigated the association of vitamin D deficiency, slipped upper femoral epiphysis, obesity, hypertension, and BD.

### Etiology

The etiology is multifactorial with genetic susceptibility and mechanical overload leading to osteochondrosis in the proximal tibial epiphysis and physis and ending in physical bars. Blacks and Hispanic obese males being the most affected (DMTS & De Leucio, 2020).

### Epidemiology

There are two types, childhood that affected the age group 2-5 years and usually bilateral and more severe and a less severe unilateral adolescent variant (>10 years). With an intermediate type in-between. Black obese children are more affected in the Americas and Caribbean. Besides, the disease is more severe. However, these associations are not observed in other parts of the World (Janoyer, 2019).

### Diagnosis

Clinically the disease presented by bowing of tibia, limb shortening, and osteoarthritis of the knee joint.

*X-ray:* is the mainstay of diagnosis, Langenskiold classification is widely used with minimal inter-observer and intra-observer

bias. The classification is based on epiphyseal depression and fragmentation at the proximal medial tibia. Six grades ranging from Medio-distal beaking of the upper proximal tibial metaphysis (stage 1) to closure with bony bridge (Langenskiold, 1952; Khanfour, 2012). Long-leg is needed (from hip to ankle bilaterally). Drennan angle (Metaphyseal-diaphyseal Angle) is a perpendicular line drawn from metaphyseal beaks along the tibial axis. An angle of less than 10° resolve in 95% of patients and close observation is needed for 11-16° (Park *et al.*, 2019; DMTS & De Leucio, 2020). A magnetic resonance staging is also present. However, X-ray staging is widely used. Importantly, staging is only needed for the infantile type of BD.

*Magnetic resonance imaging*

Although the main pathology is the enlargement of medial menisci and mid-coronal thickness of the medial tibial epiphyseal cartilage. However, medial femoral epiphyseal cartilage may show increased signals in half of the patients. MRI is more accurate than a radiograph (detects the early cartilaginous changes) helps to delineate the extent of the disease in the lateral knee and other knee compartments (Ho-Fung *et al.*, 2013).

*Treatment*

Follow-up is vital as spontaneous regression is observed in the infantile variant. The treatment is a complex surgery, so a thorough evaluation and planning for all deformities are needed. The severity and maturity of the patients are the two major determinants of the intervention. The goal of the treatment is to correct the three-dimensional deformity with minimal recurrence. Immature patients with moderate deformities are better treated with guided growth, while osteotomy or physeal distraction are good choices for severely affected patients who are more mature (de Pablos *et al.*, 2018). Brace use is controversial, it might be helpful in non-obese children before 3 years of age, an osteotomy is needed before age four (Sabharwal & Sabharwal, 2017).

*Graded growth*

A minimum of four years of growth is needed, the treatment is based on the principle of compression inhibits longitudinal growth. Tension band plating, pinning, and Hemiepiphysiodesis of the lateral epiphysis with staples are used.

*Prognosis*

The prognosis is good in the infantile form, early detection and proper treatment are vital to prevent progression, recurrence, and complications.

*A multidisciplinary approach for effective care*

A collaborative teamwork is vital including a pediatric orthopedic Surgeon, Physical medicine and rehabilitation professionals for early rehabilitation, Orthotists if a brace is needed, and metabolic physician for the management of the associated metabolic disorders (DMTS & De Leucio, 2020).

*Recurrence*

A high recurrence rate was observed among patients with gross deformity with delayed presentation, and medial metaphyseal Slope (Laoharajanaphand *et al.*, 2019), while the relationship with demographic factors including age is controversial (LaMont *et al.*, 2019; Chotigavanichaya *et al.*, 2002).

*The importance of blount's disease and its confusing tail with rickets*

Blount's disease is increasingly diagnosed due to the global rise of obesity among children, BD is a rickets mimicker, if not correctly diagnosed and managed promptly, and lethal complications might develop including deformities of the distal femur, knee, and tibia, in addition to short stature and premature osteoarthritis (Bhattacharjee *et al.*, 2016). **Table 1** illustrates a comparison between Blount,s disease and rickets.

**Table 1.** Blount's Disease versus Rickets

Character	Blount's disease	Rickets
Cupping, fraying, and splaying of metaphyses	Absent	Present
Deformity	Proximal tibial deformity with medial beaking	Diffuse bowing throughout the bone
Obesity, African ethnicity, female sex, early walking factors	Associated	Not necessarily
Involvement of upper limbs and enlargement of the costochondral junction	Not present	May be present
Vitamin D deficiency	Weak association	Strong association

*Differential diagnoses*

Other differential diagnoses are physiological bowing in which improvement in tibial metaphyseal-diaphyseal angle is observed on follow-up avoiding unnecessary X-rays (Park *et al.*, 2019), importantly, stage-1 of BD has one in three chance of healing with follow-up. Other differential diagnoses are skeletal dysplasia and fibular hemimelia.

*The association between vitamin D deficiency and blount's disease*

A retrospective study published in the United States concluded the association of vitamin D deficiency with BD. Besides, the association was strong in males with very low vitamin D levels (<16 ng/mL) (Montgomery *et al.*, 2010). A study was conducted in South Africa among fifty patients with BD 30 with infantile, four juvenile, and 16 adolescent. The study showed no differences between BD and the normal population regarding vitamin D status (Lisenda *et al.*, 2016). Another study from Malawi showed no difference between children with rickets and BD regarding vitamin D level (Braithwaite *et al.*, 2016). The author found a low calcium level leading to secondary hyperthyroidism and low phosphate level.

*Blount disease and vitamin D deficiency Meta-analysis*

## MATERIALS AND METHODS

We searched the PubMed, Cochrane Library, and Google Scholar for recent trends in varus deformities; in addition, we searched the grey literature and screened the references of the included studies. The keywords "Varus deformities", "Blount disease", "rickets", "vitamin D deficiency", were used with protean "AND and OR". We identified 245 articles, of them eight full text were screened, and only three evaluated the association of Blount disease and vitamin D deficiency and were eligible for meta-analysis, other studies were included in a narrative review. The studies pooled in the meta-analysis included 1924 patients and 1661 events.

Study or Subgroup	Experimental		Control		Weight	Odds Ratio M-H, Random, 95% CI
	Events	Total	Events	Total		
Braithwaite et al. 2016	4	22	4	22	31.1%	1.00 [0.22, 4.63]
Lisenda et al. 2016	8	50	4	50	32.6%	2.19 [0.61, 7.81]
Montgomery et al. 2010	652	890	89	890	36.3%	24.66 [18.92, 32.12]
<b>Total (95% CI)</b>		<b>962</b>		<b>962</b>	<b>100.0%</b>	<b>4.13 [0.45, 38.10]</b>
Total events	664		97			
Heterogeneity: Tau <sup>2</sup> = 3.52; Chi <sup>2</sup> = 28.79, df = 2 (P < 0.00001); I <sup>2</sup> = 93%						
Test for overall effect: Z = 1.25 (P = 0.21)						

## RESULTS AND DISCUSSION

No association between vitamin D deficiency and BD (odds ratio, 4.13, 95% CI, 0.45-38.10, P-value, 0.21). However, the small number of the study included and considerable heterogeneity limited our results (I<sup>2</sup> =93%, Chi-square, 28.79, and df=2). Also, we compared vitamin D status with that in the general population in the studies countries when no face-to-face comparison is available (Mastala *et al.*, 2013; Kija *et al.*, 2019). **Figure 1.** The contradicting results might be explained by the different cut-off values used (16 versus 30 nmol/L). Also, the former study assessed obese children and the later study group was overweight.



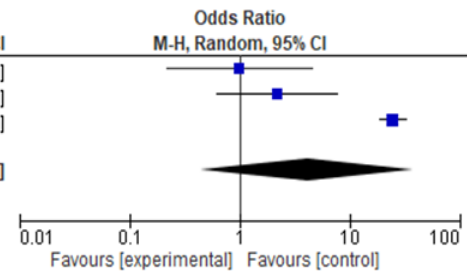

**Figure 1.** Blount disease and vitamin D deficiency

#### Obesity, and Obstructive Sleep Apnea and Postoperative Complications

Obstructive sleep apnea among patients with Blount's disease is underdiagnosed despite the grave post-surgical complications including arrhythmia, atelectasis, and respiratory failure. The primary driver of these complications is obesity, which may be present in 100% of patients (Jardaly *et al.*, 2020). Importantly, the associated sarcopenia may add greatly to the suffering of patients with the disease. The association between diabetes mellitus, hypertension, and hypothyroidism were also reported (Bowen *et al.*, 2009; Taussig *et al.*, 2016; Kadowaki *et al.*, 2017; Aly *et al.*, 2020).

## CONCLUSION

Blount disease (BD) is a great mimicker of rickets. However, no association was found between the disease and vitamin D deficiency.

**ACKNOWLEDGMENTS:** The authors would like to acknowledge the Saudi Digital library for accessing the data.

**CONFLICT OF INTEREST:** None

**FINANCIAL SUPPORT:** Self-funded

**ETHICS STATEMENT:** We did not include any study on humans or animals published by the authors.

## REFERENCES

Aly, W. W., Mohamed, A. H., Farid, T. M., Mortagy, A. K., & Saad, W. E. S. (2020). Prevalence of Sarcopenia and its relation

to Vitamin D in elderly females. *Medical Science*, 24(103), 1276-1286.

Bhattacharjee, R., Chakraborty, P. P., Roy, A., & Biswas, S. N. (2016). Blount's disease: a rickets mimicker. *Case Reports*, 2016, bcr2016215682. doi:10.1136/bcr-2016-215682

Bowen, J. R., Assis, M., Sinha, K., Hassink, S., & Littleton, A. (2009). Associations among slipped capital femoral epiphysis, tibia vara, and type 2 juvenile diabetes. *Journal of Pediatric Orthopaedics*, 29(4), 341-344. doi:10.1097/BPO.0b013e3181a53b29

Braithwaite, V. S., Freeman, R., Greenwood, C. L., Summers, D. M., Nigdikar, S., Lavy, C. B. D., Offiah, A. C., Bishop, N. J., Cashman, J., & Prentice, A. (2016). The aetiology of rickets-like lower limb deformities in Malawian children. *Osteoporosis International*, 27(7), 2367-2372. doi:10.1007/s00198-016-3541-7

Chotigavanichaya, C., Salinas, G., Green, T., Moseley, C. F., & Otsuka, N. Y. (2002). Recurrence of varus deformity after proximal tibial osteotomy in Blount disease: long-term follow-up. *Journal of Pediatric Orthopaedics*, 22(5), 638-641.

de Pablos, J., Arbeloa-Gutierrez, L., & Arenas-Miquelez, A. (2018). Update on treatment of adolescent Blount disease. *Current Opinion in Pediatrics*, 30(1), 71-77. doi:10.1097/MOP.0000000000000569

DMTS, S., & De Leucio, A. (2020). Blount Disease. StatPearls [Internet]. <https://www.ncbi.nlm.nih.gov/books/NBK560923/>

Ho-Fung, V., Jaimes, C., Delgado, J., Davidson, R. S., & Jaramillo, D. (2013). MRI evaluation of the knee in children with infantile Blount disease: tibial and extra-tibial findings. *Pediatric Radiology*, 43(10), 1316-1326. doi:10.1007/s00247-013-2686-1

- Huang, Y., Gu, J., Zhou, Y., & Li, Y. (2014). Osteotomy at the distal third of tibial tuberosity with LCP L-buttruss plate for correction of tibia vara. *Journal of Orthopaedic Surgery and Research*, 9(1), 1-9. doi:10.1186/1749-799X-9-9
- Jamil, K., Rashid, A. A., & Ibrahim, S. (2015). Tibia vara and slipped upper femoral epiphysis: is there an association?. *Journal of Pediatric Orthopaedics B*, 24(1), 46-49. doi:10.1097/BPB.000000000000101
- Janoyer, M. (2019). Blount disease. *Orthopaedics & Traumatology: Surgery & Research*, 105(1), S111-S121. doi:10.1016/j.otsr.2018.01.009
- Jardaly, A., McGwin Jr, G., & Gilbert, S. R. (2020). Blount Disease and Obstructive Sleep Apnea: An Under-recognized Association?. *Journal of Pediatric Orthopaedics*, 40(10), 604-607. doi:10.1097/BPO.0000000000001591
- Kadowaki, S., Hori, T., Matsumoto, H., Kanda, K., Ozeki, M., Shirakami, Y., Kawamoto, N., Ohnishi, H., & Fukao T. (2017). Prepubertal onset of slipped capital femoral epiphysis associated with hypothyroidism: a case report and literature review. *BMC Endocrine Disorders*, 17(1), 59. doi:10.1186/s12902-017-0210-6.
- Khanfour, A. A. (2012). Does langenskiold staging have a good prognostic value in late onset tibia vara?. *Journal of Orthopaedic Surgery and Research*, 7(1), 23. doi:10.1186/1749-799X-7-23
- Kija, E., Gidal, B. E., Shapson-Coe, A., Cader, S., van der Watt, G., Delpont, S., & Wilmschurst, J. M. (2019). Vitamin D abnormalities and bone turn over analysis in children with epilepsy in the Western Cape of South Africa. *Seizure*, 69, 186-192. doi:10.1016/j.seizure.2019.04.020
- LaMont, L. E., McIntosh, A. L., Jo, C. H., Birch, J. G., & Johnston, C. E. (2019). Recurrence after surgical intervention for infantile tibia vara: assessment of a new modified classification. *Journal of Pediatric Orthopaedics*, 39(2), 65-70. doi:10.1097/BPO.0000000000000933
- Langenskiold, A. (1952). Tibia vara (osteocondrosis deformans tibiae) a survey of 23 cases. *Acta Chirurgica Scandinavica*, 103, 1-22.
- Laoharajanaphand, T., Ariyawatkul, T., Kaewpornsawan, K., Chotigavanichaya, C., Wongcharoenwatana, J., & Eamsobhana, P. (2019). Medial metaphyseal slope as a predictor of recurrence in Blount disease. *Orthopaedic Surgery*, 11(3), 474-480. doi:10.1111/os.12491
- Li, Y., Spencer, S. A., & Hedequist, D. (2013). Proximal tibial osteotomy and Taylor Spatial Frame application for correction of tibia vara in morbidly obese adolescents. *Journal of Pediatric Orthopaedics*, 33(3), 276-281. doi:10.1097/BPO.0b013e31828800fe
- Lisenda, L., Simmons, D., Firth, G. B., Ramguthy, Y., Kebashni, T., & Robertson, A. J. (2016). Vitamin D status in Blount disease. *Journal of Pediatric Orthopaedics*, 36(5), e59-e62. doi:10.1097/BPO.0000000000000607
- Mastala, Y., Nyangulu, P., Banda, R. V., Mhemedi, B., White, S. A., & Allain, T. J. (2013). Vitamin D deficiency in medical patients at a central hospital in Malawi: a comparison with TB patients from a previous study. *PLoS One*, 8(3), e59017. doi:10.1371/journal.pone.0059017
- Montgomery, C. O., Young, K. L., Austen, M., Jo, C. H., Blasier, R. D., & Ilyas, M. (2010). Increased risk of Blount disease in obese children and adolescents with vitamin D deficiency. *Journal of Pediatric Orthopaedics*, 30(8), 879-882. doi:10.1097/BPO.0b013e3181f5a0b3
- Özkan, A., Atmaca, H., Mutlu, I., Celik, T., Ugur, L., & Kisioglu, Y. (2013). Stress distribution comparisons of foot bones in patient with tibia vara: a finite element study. *Acta of Bioengineering and Biomechanics*, 15(4), 67-72.
- Park, B. K., Park, K. B., Kwak, Y. H., Jin, S., Kim, H. W., & Park, H. (2019). A comparative evaluation of tibial metaphyseal-diaphyseal angle changes between physiologic bowing and Blount disease. *Medicine*, 98(17), e15349. doi:10.1097/MD.00000000000015349
- Pereira-Santos, M., Costa, P. R. D. F., Assis, A. M. O. D., Santos, C. A. D. S. T., & Santos, D. B. D. (2015). Obesity and vitamin D deficiency: a systematic review and meta-analysis. *Obesity Reviews*, 16(4), 341-349. doi:10.1111/obr.12239.
- Rasheed, A. M., Alhejaily, Y. A., Smaism, M. S., Alsadhan, N. A., & Al Homoud, H. (2020). Determination of obesity classifications as a factor of comorbidity and their relations with joints involvement among patients with rheumatoid arthritis, king Saud medical city 2019-2020. *Medical Science*, 24(106), 4558-4565.
- Sabharwal, S., & Sabharwal, S. (2017). Treatment of infantile Blount disease: an update. *Journal of Pediatric Orthopaedics*, 37, S26-S31. doi:10.1097/BPO.0000000000001027
- Sanghrajka, A. P., Hill, R. A., Murnaghan, C. F., Simpson, A. H. R. W., & Bellemore, M. C. (2012). Slipped upper tibial epiphysis in infantile tibia vara: three cases. *The Journal of bone and joint surgery. British Volume*, 94(9), 1288-1291. doi:10.1302/0301-620X.94B9.28271
- Taussig, M. D., Powell, K. P., Cole, H. A., Nwosu, S. K., Hunley, T., Romine, S. E., Iwinski, H., Talwalkar, V., War Hoover, T., Lovejoy, S. A., et al. (2016). Prevalence of hypertension in pediatric tibia vara and slipped capital femoral epiphysis. *Journal of Pediatric Orthopaedics*, 36(8), 877-883. doi:10.1097/BPO.0000000000000569
- Tsibidakis, H., Kanellopoulos, A. D., Sakellariou, V. I., Soultanis, K. C., Zoubos, A. B., & Soucacos, P. N. (2014). The role of Taylor Spatial Frame for the treatment of acquired and congenital tibial deformities in children. *Acta Orthopaedica Belgica*, 80(3), 419-425.
- Vukašinović, Z., Stefanović, B., Šešlija, I., Pavlović, M., & Živković, Z. (2013). Treatment of infantile tibia vara-18-year follow-up: A case report. *Srpski arhiv za celokupno lekarstvo*, 141(5-6), 390-394. doi:10.2298/sarh1306390v